What is the best diagnosis?

- A. Granuloma annulare
- B. Rheumatoid nodule
- C. Sarcoidosis
- D. Xanthogranuloma
- E. Tuberculoid leprosy

Deep Granuloma Annulare

Palisading
Granulo-
mas
In deep
Reticular
dermis



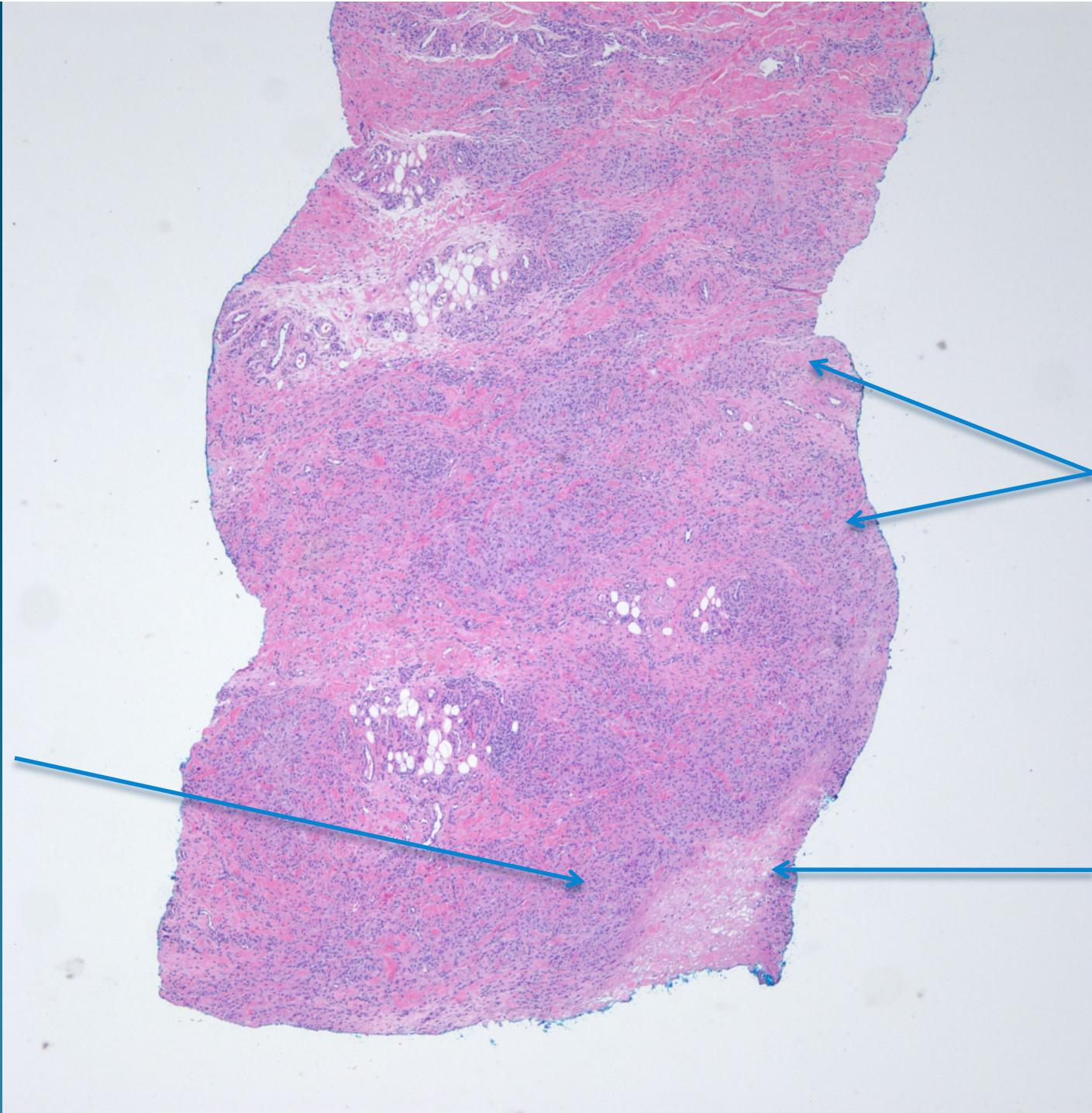

Superficial
And deep
Perivascula
And
interstitial
dermatitis

Mucinous
Necro-
biosis